

Clearstep™

Case Study 1

Viraj Chopra BDS,MDS,IQE,MSc

Patient A
Male
Age 34yrs

Chief Complaint:
Upper anterior crowding, not concerned about lower anteriors
Treated with Clearstep™ system
Time Scale: 7mths
Pre operative Pictures

Time Scale: 7 months

Pre-operative photographs



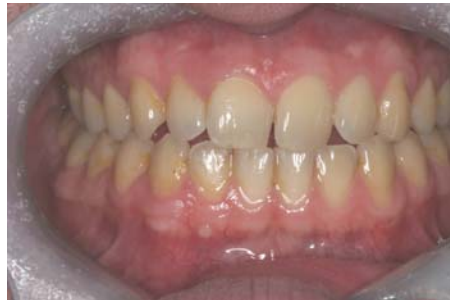

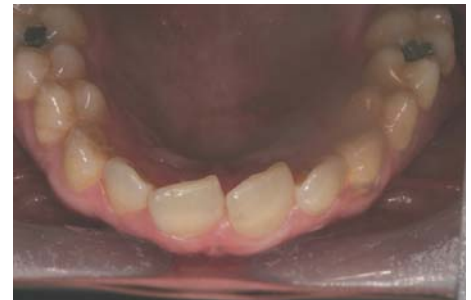

7 months Post-operative Photographs



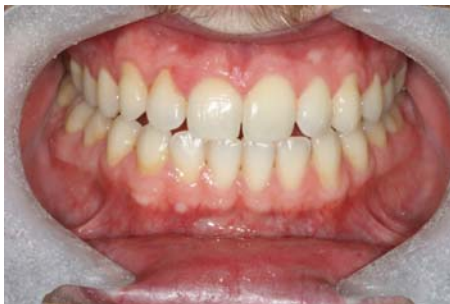

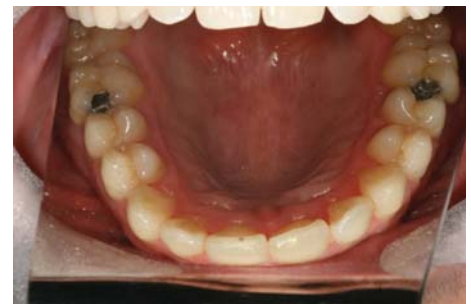

Case Study 2

Raj Bolaky BDS MFGDP(UK)RCS

Patient C
Male
Age 43

Chief Complaint
pt was unhappy with overlapping UR1, UL1 and wanted a simple solution to problem.

Options discussed were:

1. Crowns on UR1, UL1- very destructive and not recommended.
2. Porcelain veneers- will involve some tooth preparation especially on UR1.
3. Orthodontic treatment. Either conventional bracket and wire or 'invisible' braces. Treatment took 8 months to complete.
The UR1 also required mesial and distal composites to improve chipped enamel.

Patient has decided to have orthodontic treatment and has chosen the Clearstep system.

Pre-operative photographs



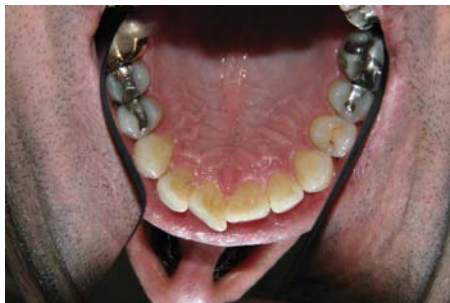

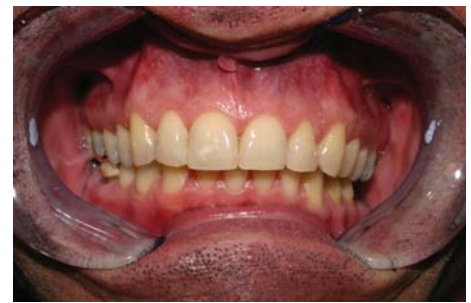

Post-operative Photograph

